

Chapter 5 –Tissues

Tissue Slides from Lab

Mrs. Michaelsen

Anatomy and Physiology

Chetek-Weyerhaeuser High School

Simple Squamous Epithelium



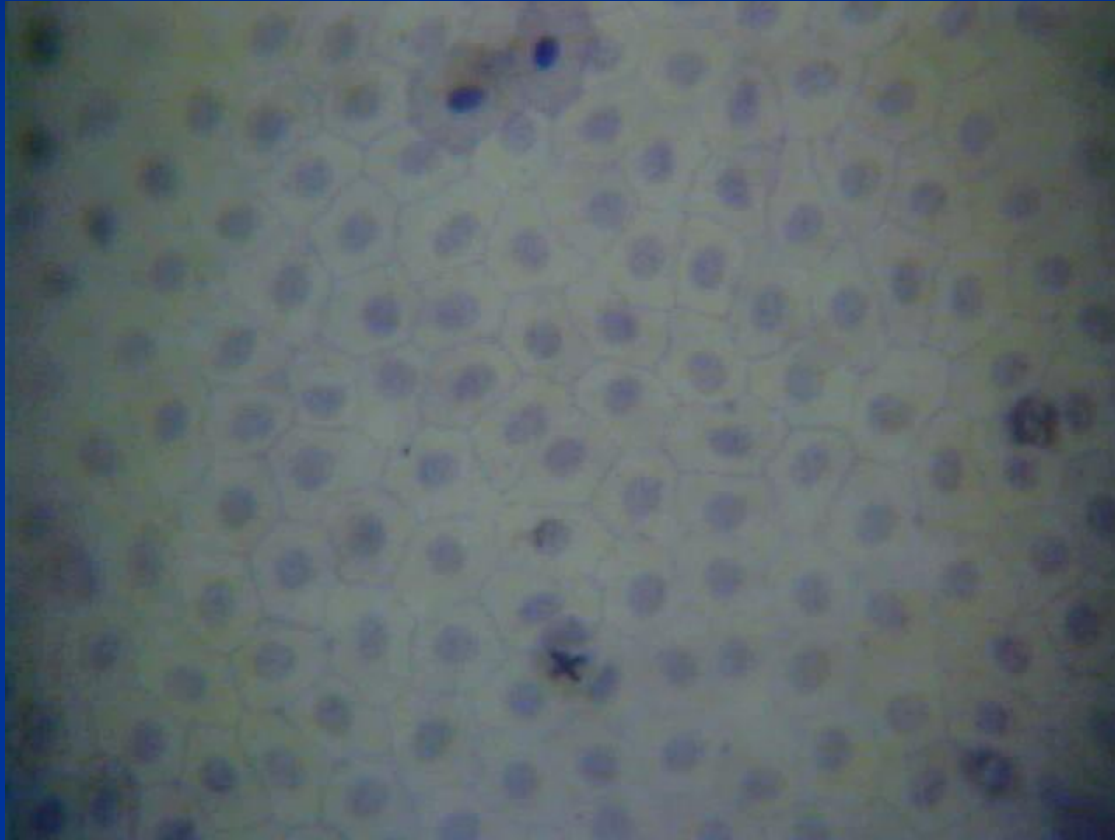

Simple Cuboidal Epithelium



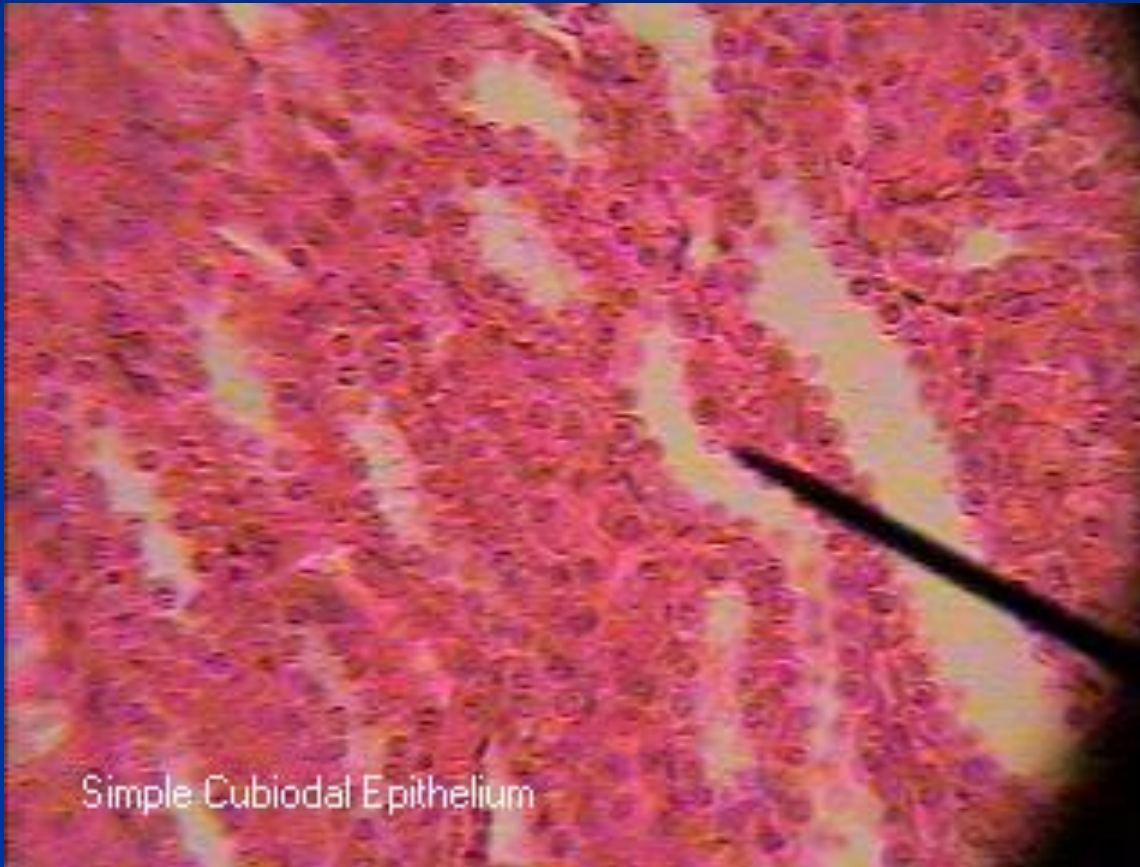

Simple Columnar Epithelium



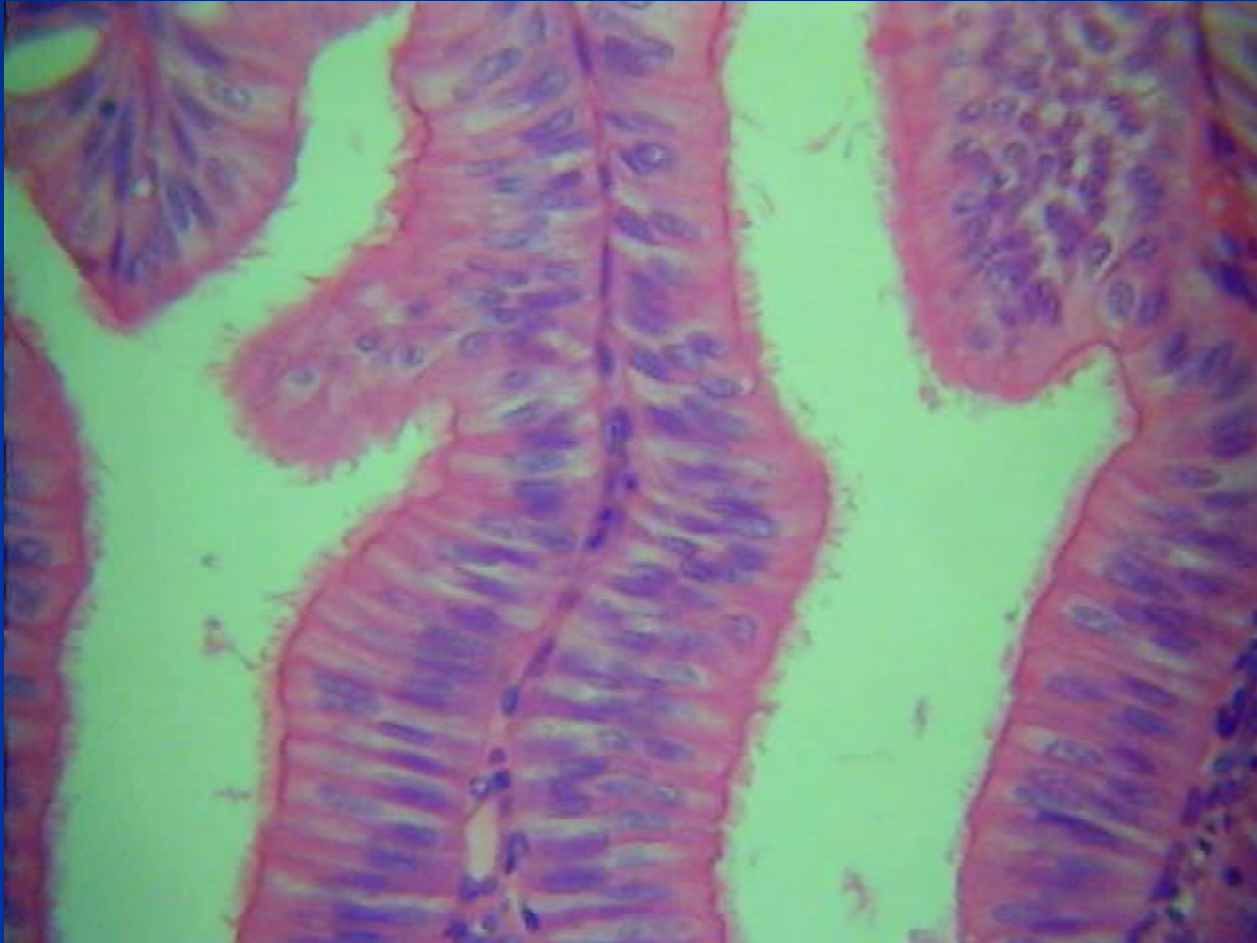

Stratified Squamous Epithelium



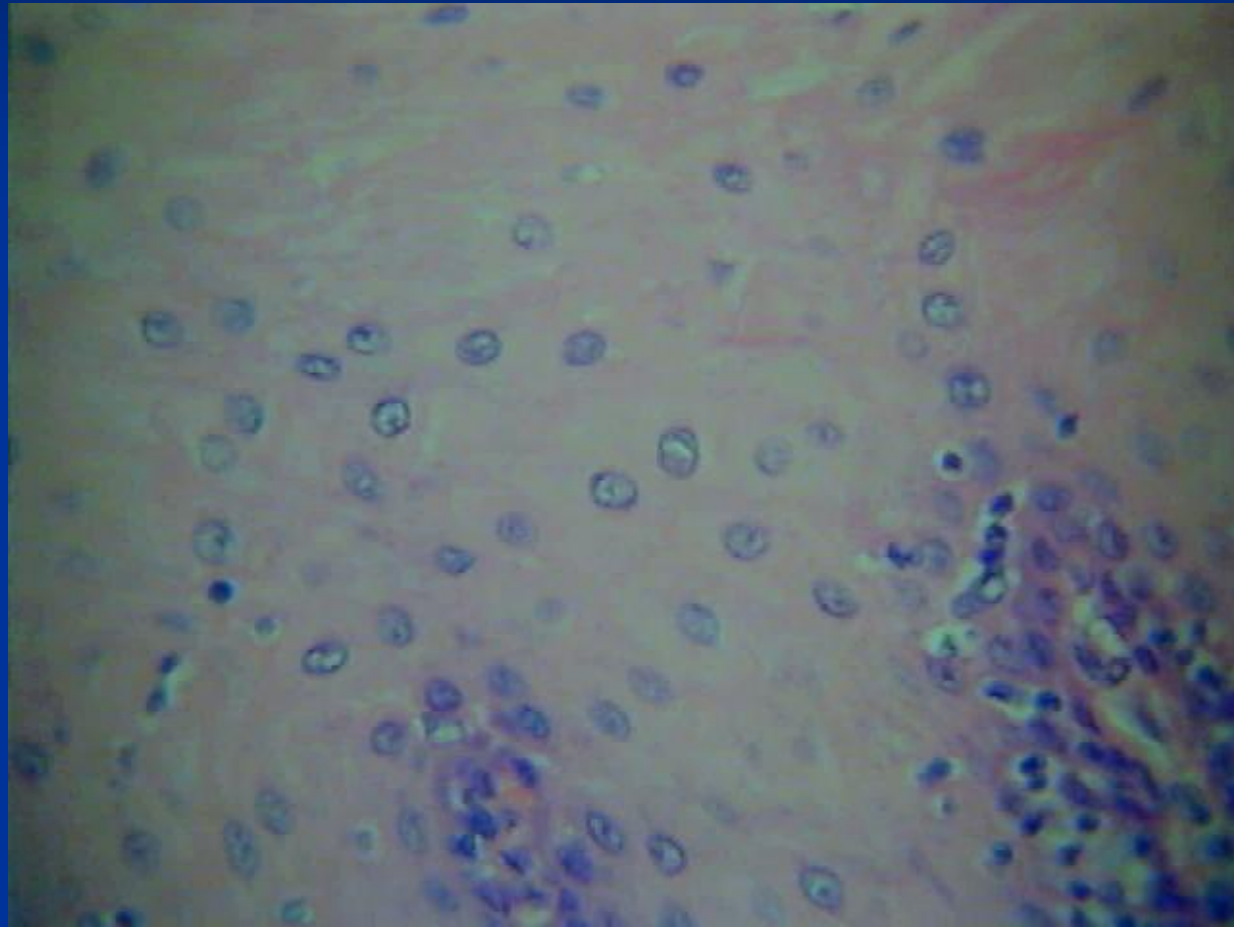

Stratified Columnar Epithelium



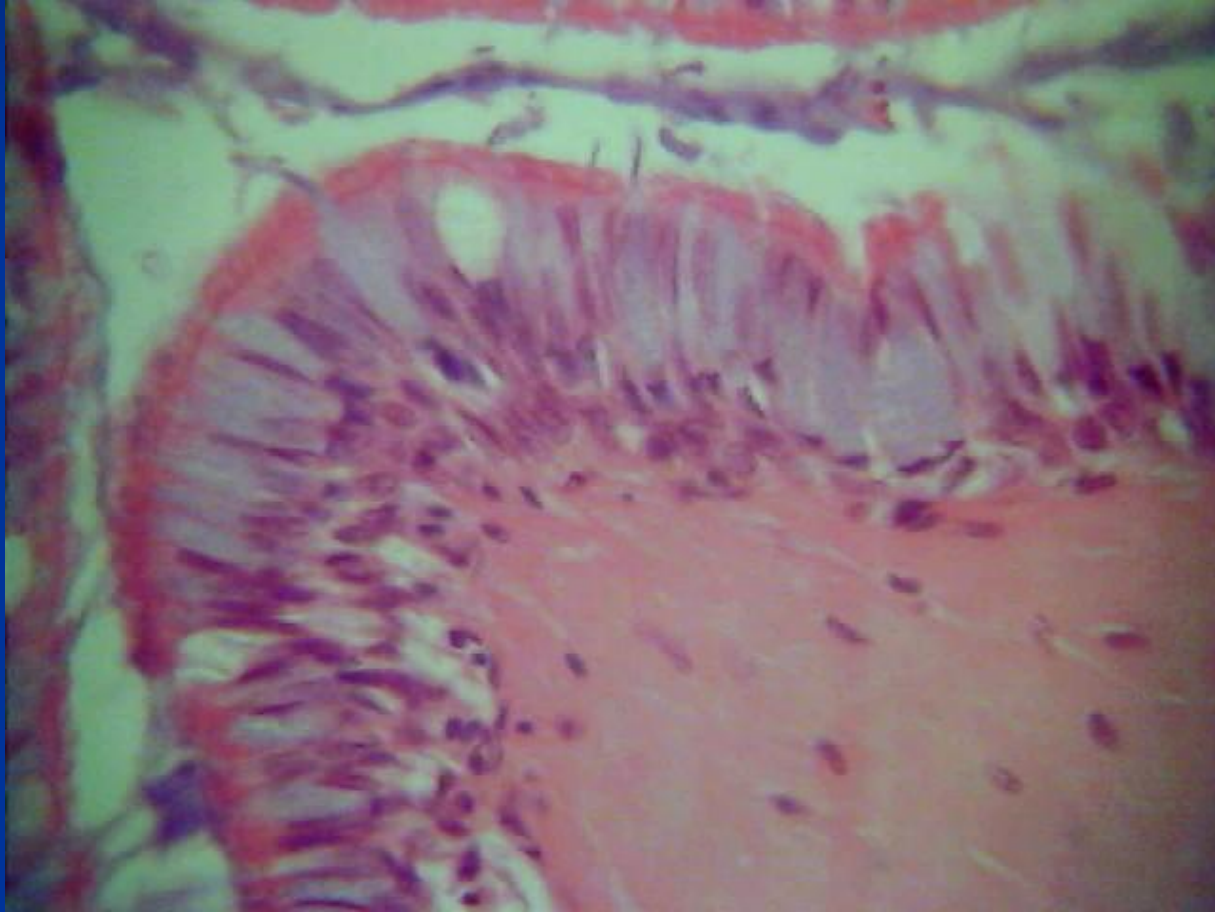

Transitional Epithelium



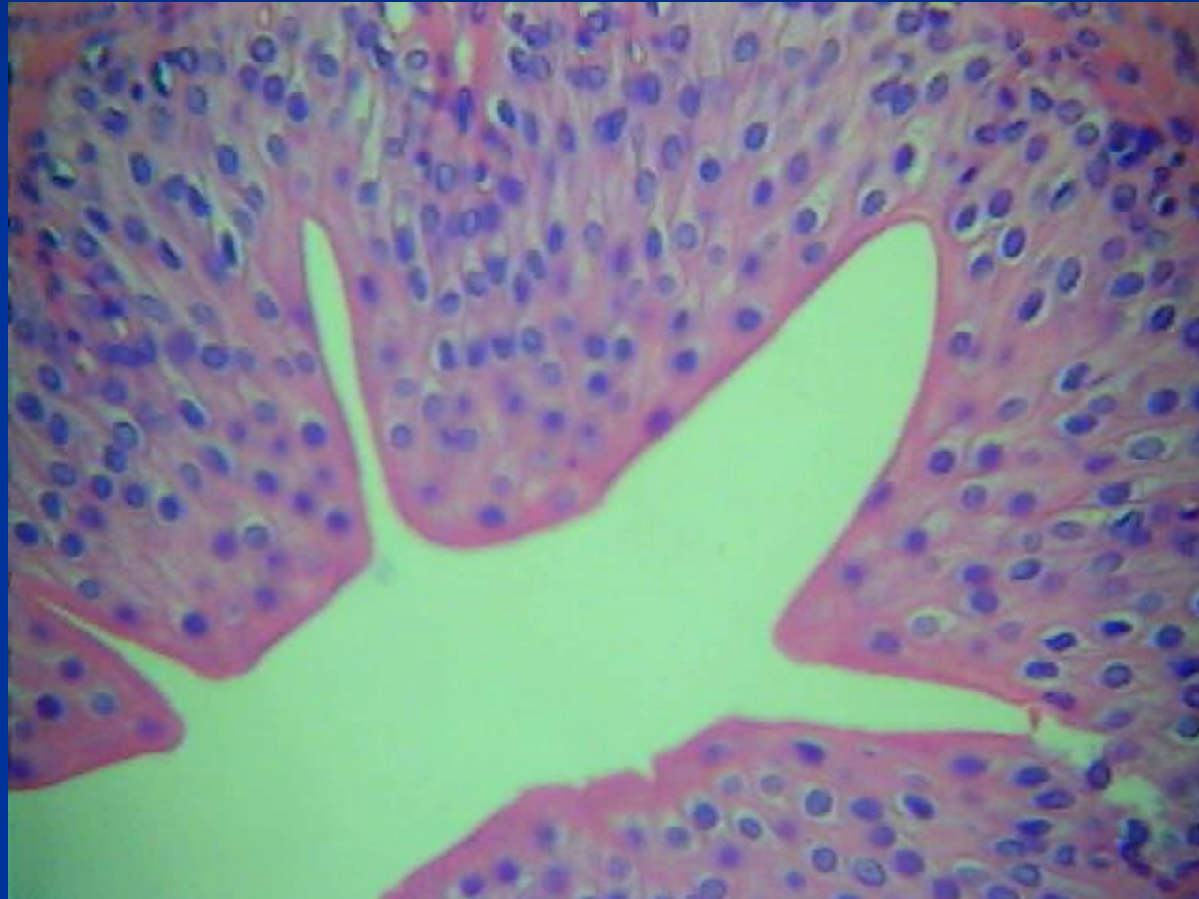

Nervous Tissue



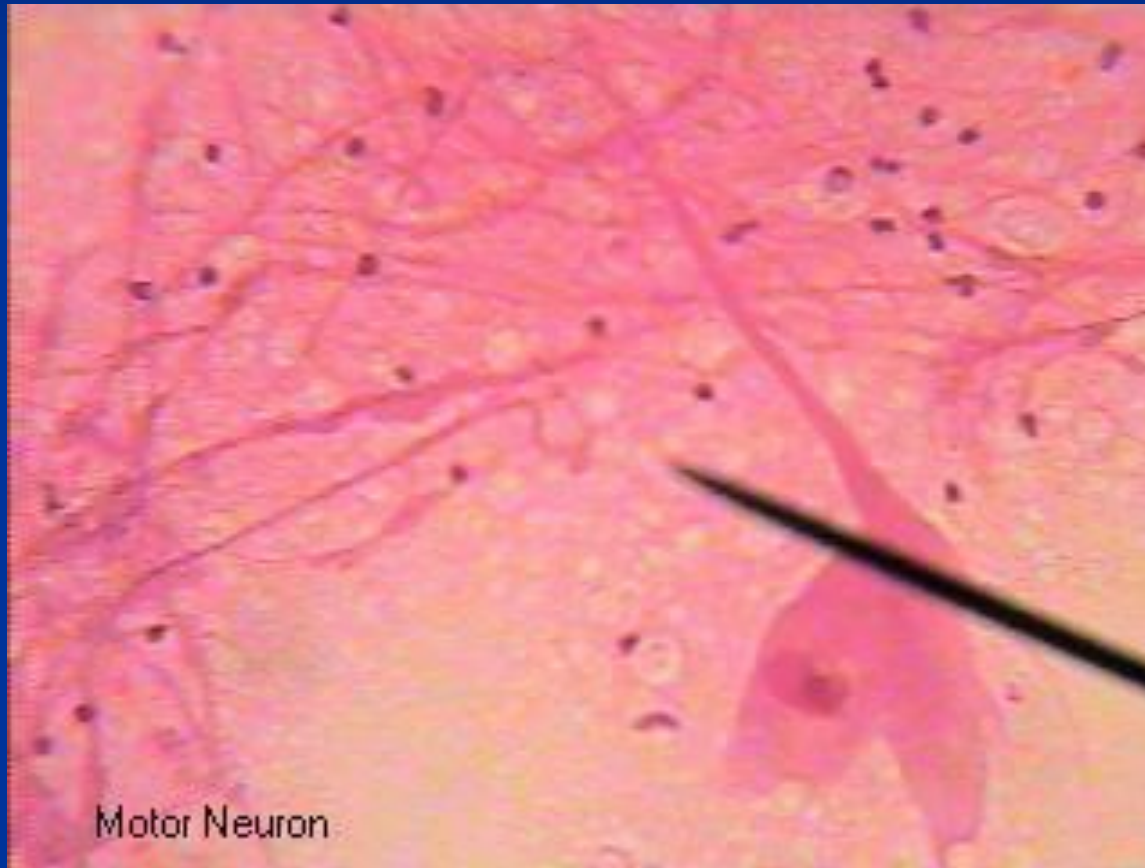

Areolar/Loose Connective

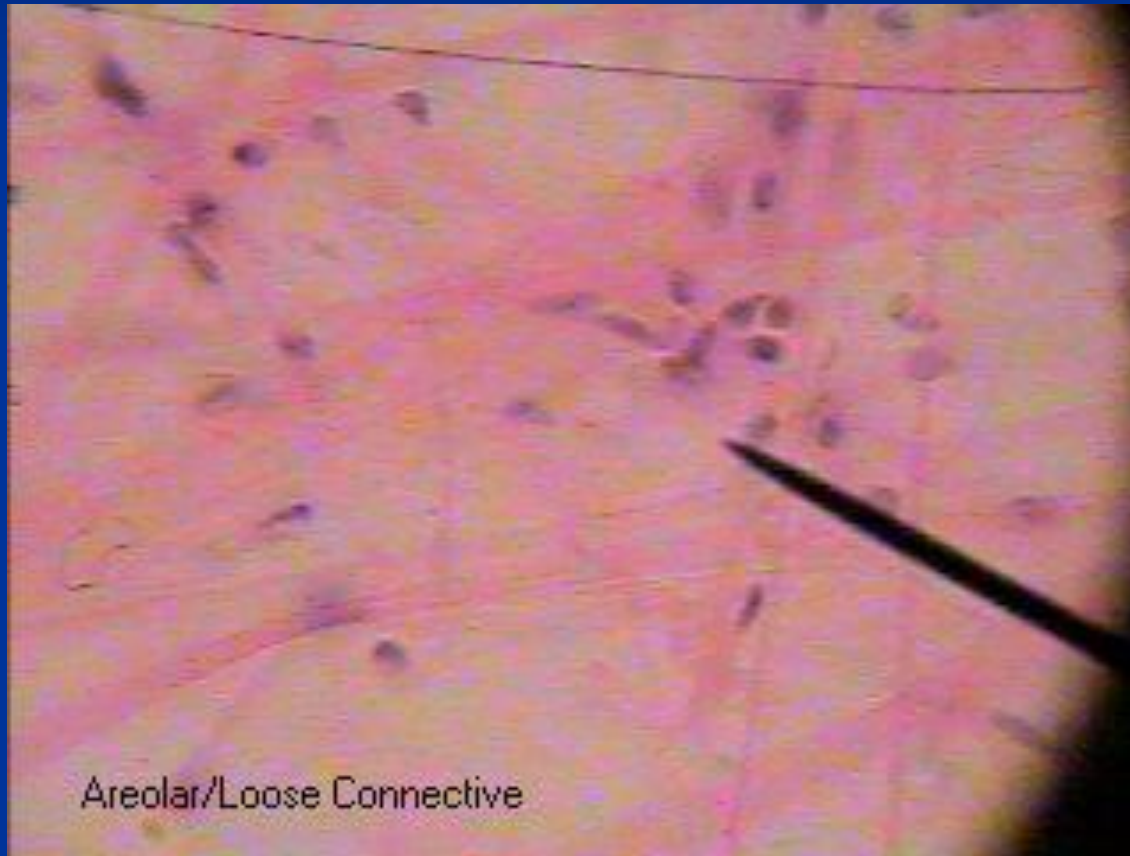

White Fibrous/Dense Connective

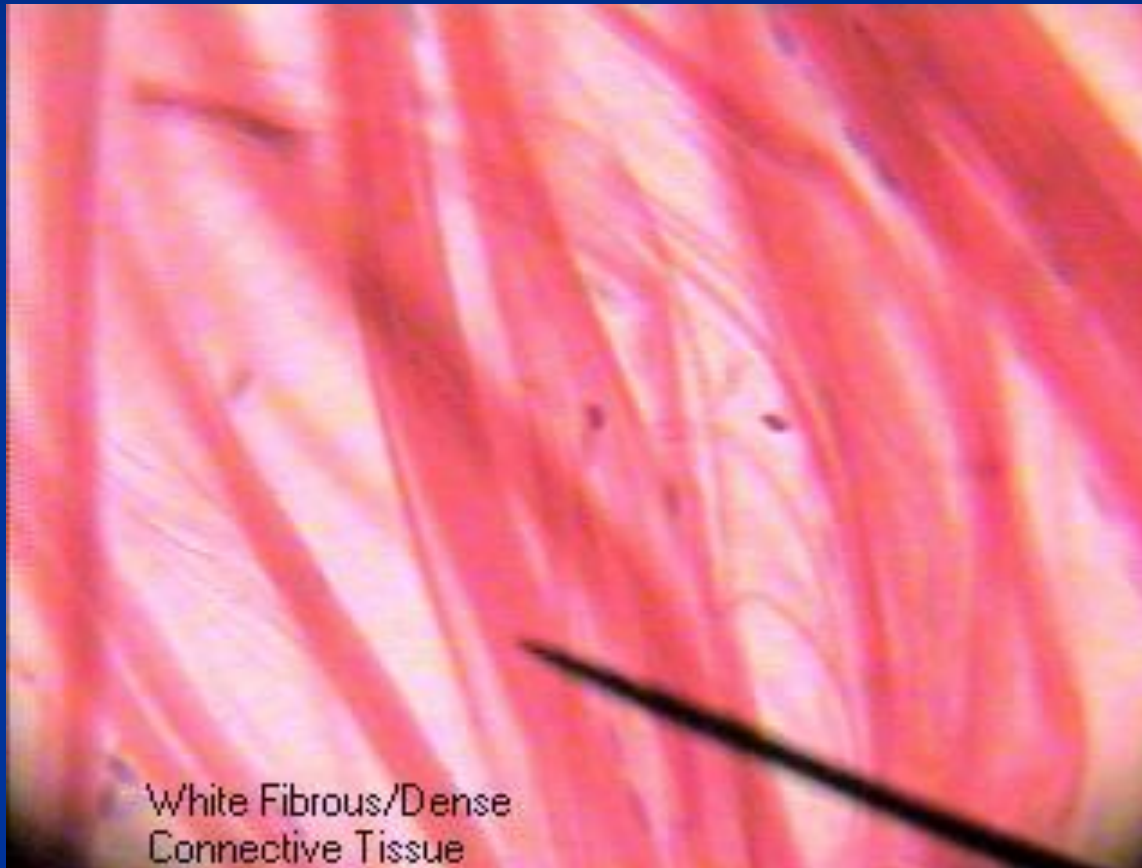

White Fibrous/Dense
Connective Tissue

Elastic Connective Tissue



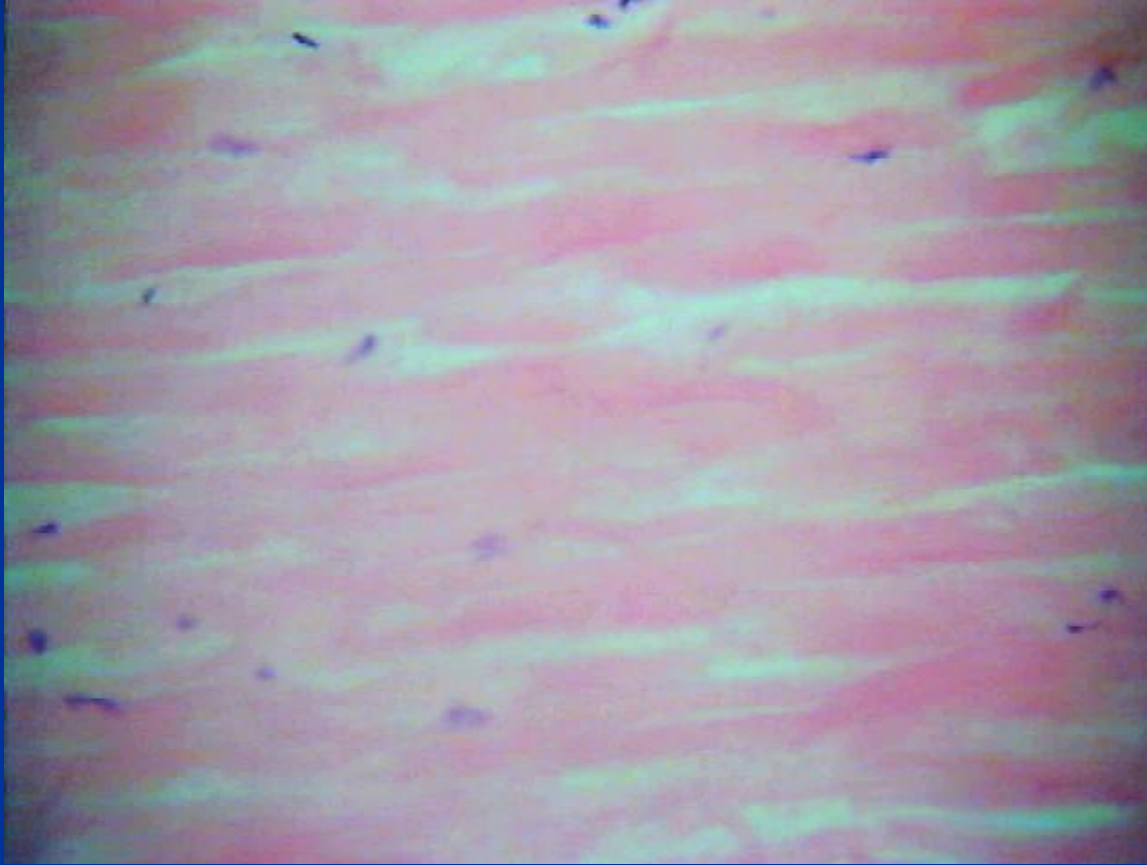

Adipose Tissue



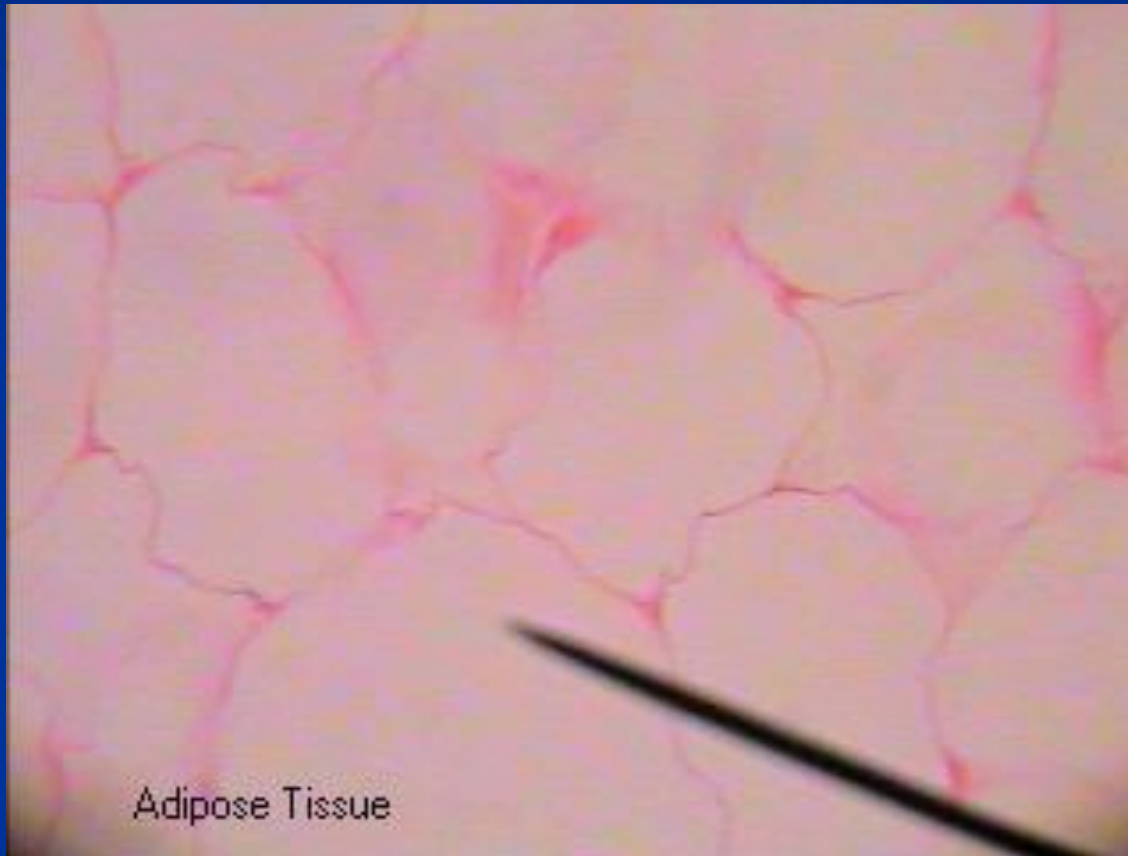

Adipose Tissue

Hyaline Cartilage



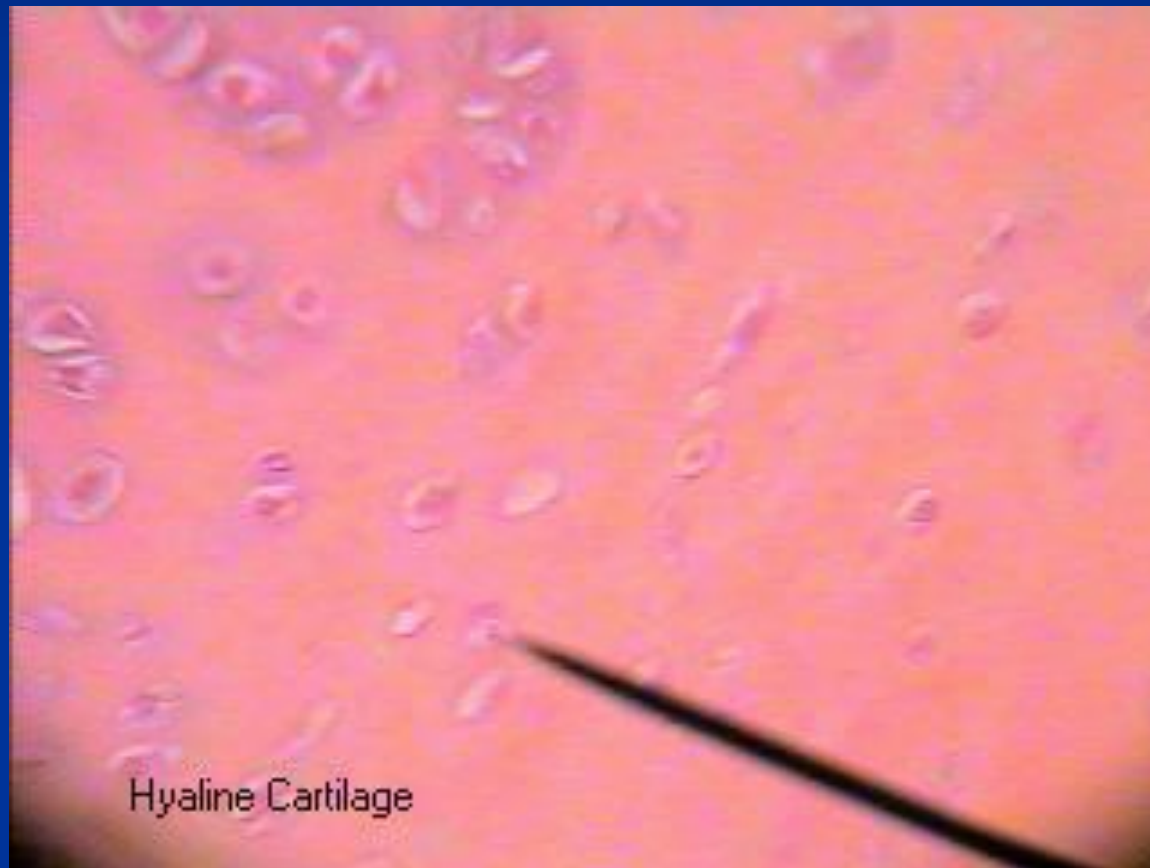

Elastic Cartilage



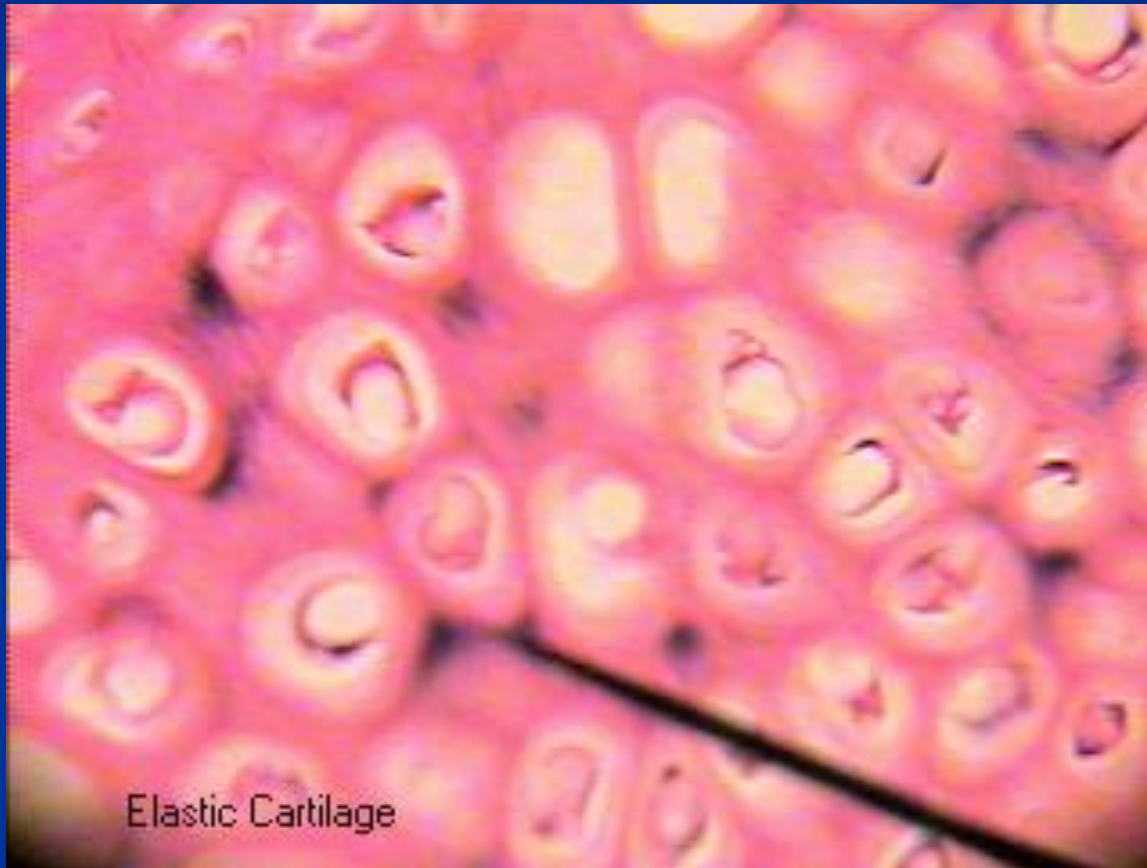

Fibrocartilage



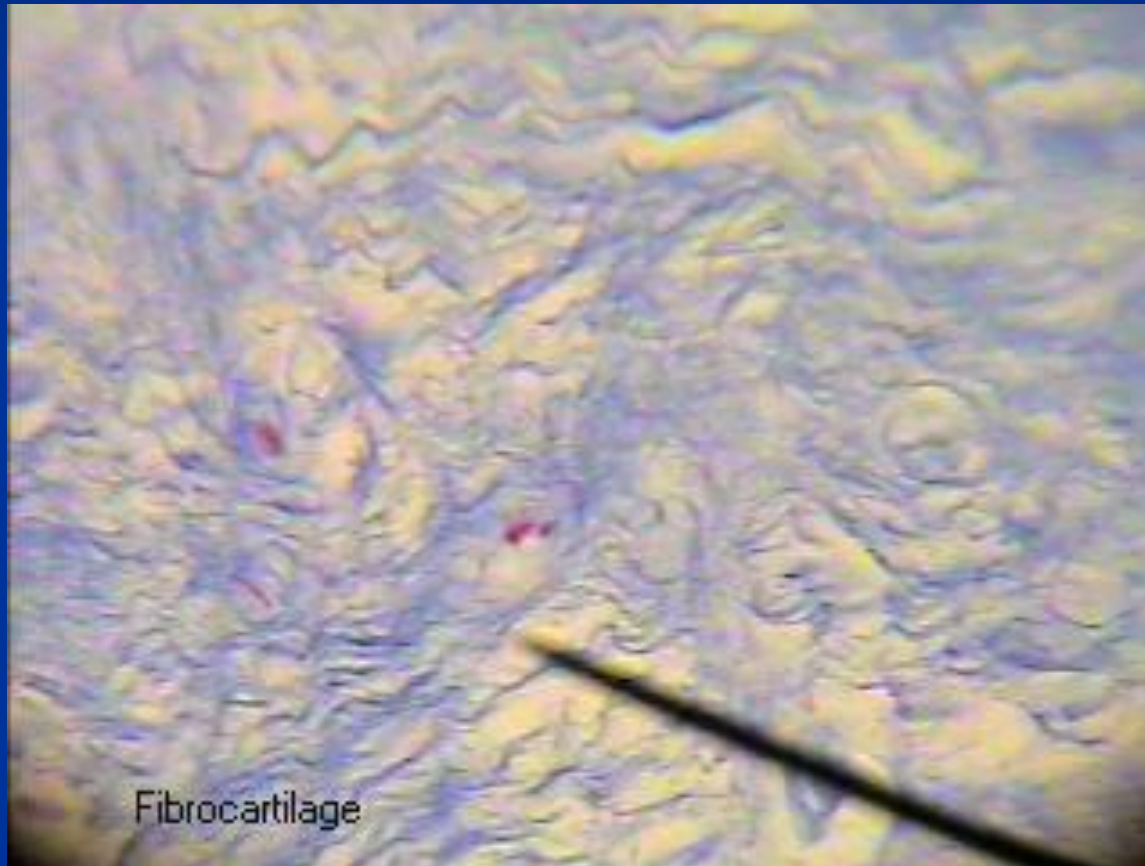

Bone Tissue



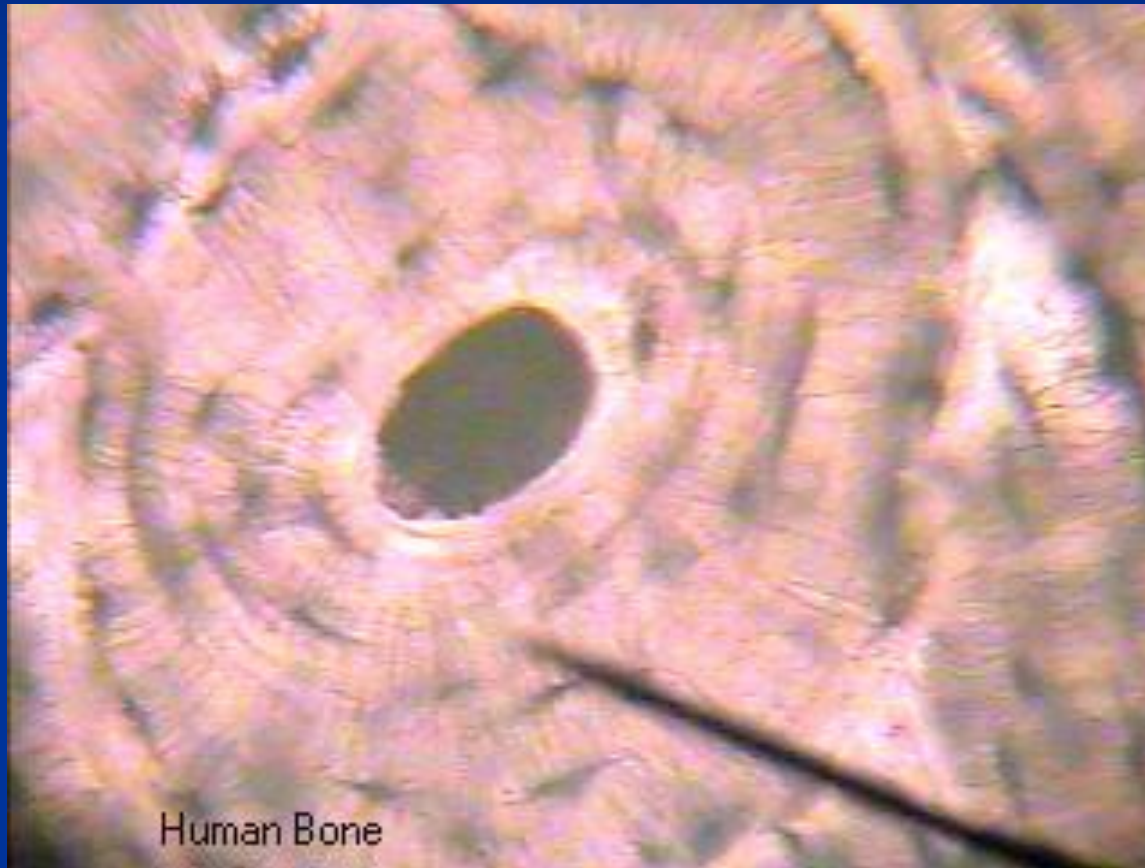

Blood



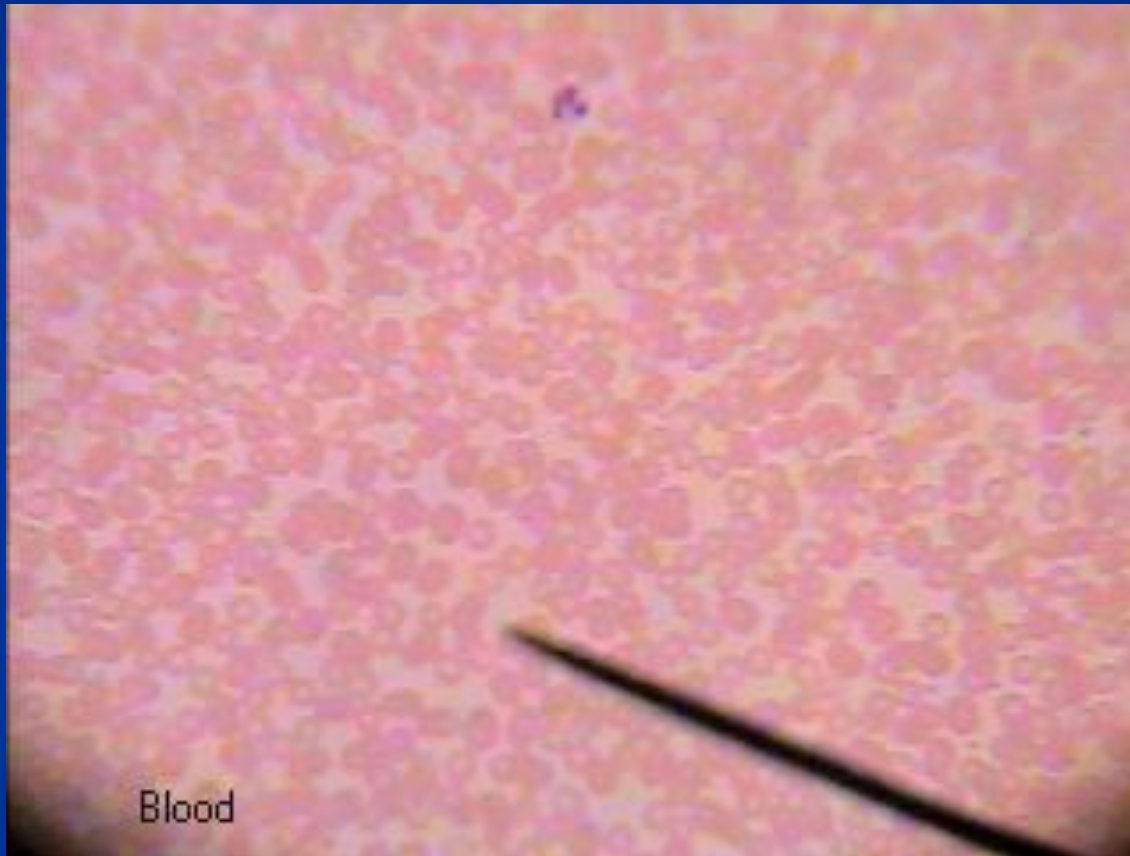

Skeletal Muscle



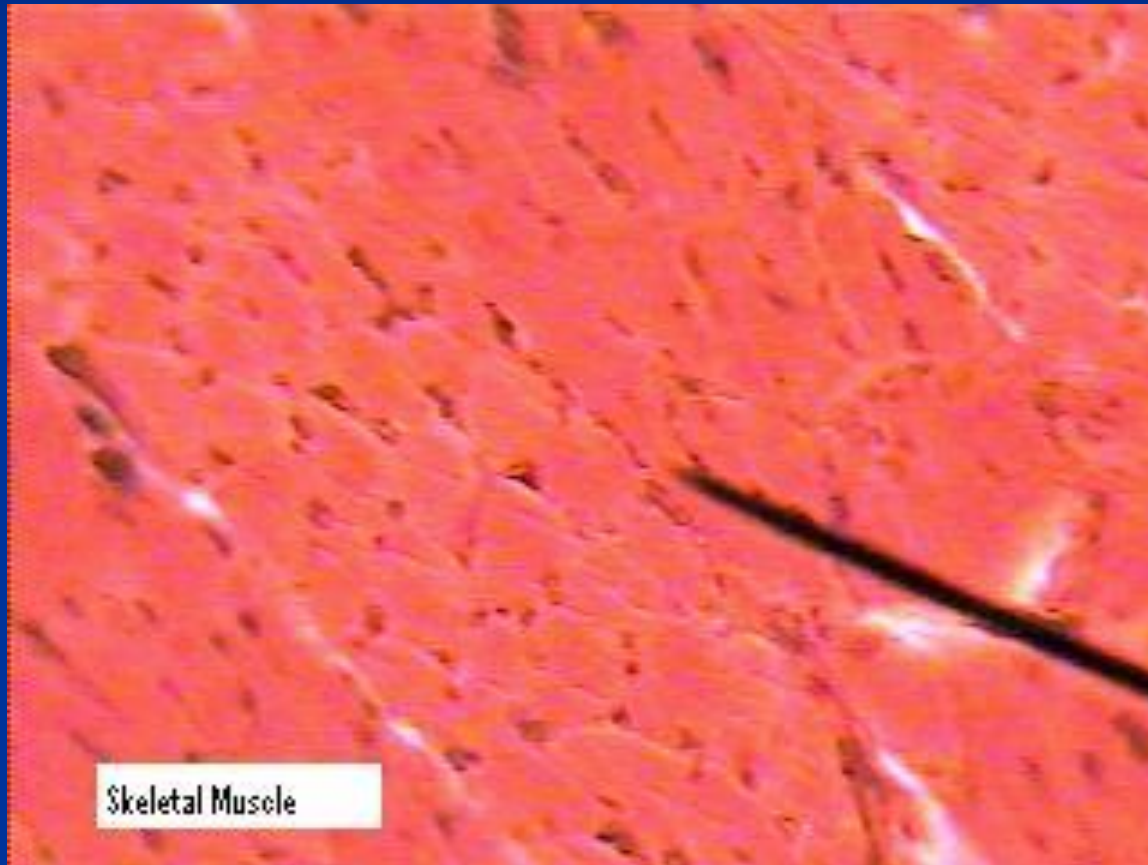

Smooth Muscle



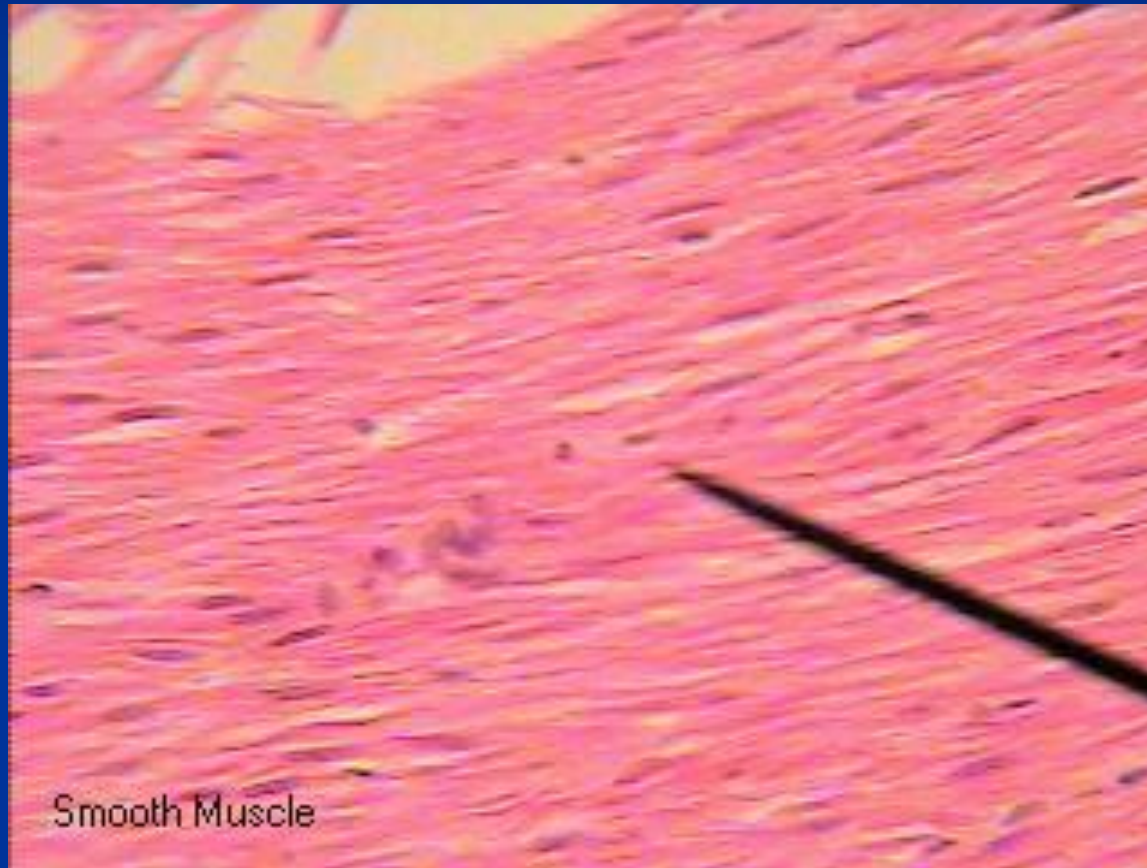

Cardiac Muscle

